

Quiz



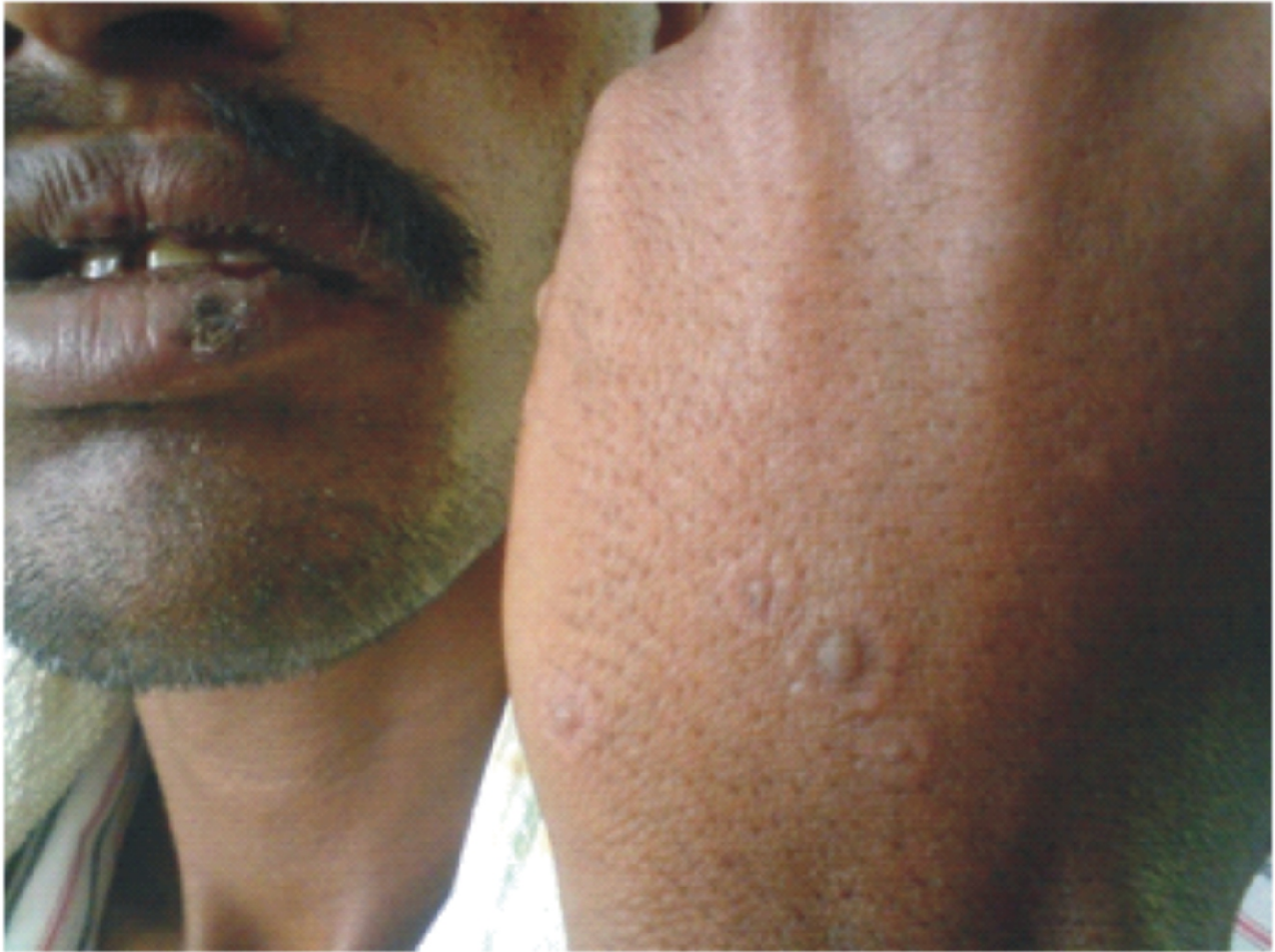

A 35yr old male patient came with history of multiple lesions over the extremities, trunk, and abdomen. Patient also gave history of recurrent vesicular lesions over the lips.

Examination revealed grouped vesicles with crusting over the angle of the left lower lip. Skin showed multiple erythematous well defined annular plaques 2-3cm diameter with three distinct zones (target lesions) over the extremities.

Q: What is your diagnosis ?

Answer on page No. 100

Corresponding author:

Dr. V. Shiva Kumar

Dept of Dermatology,

RLJH & RC, Kolar 563 101

Mob: 9886151969

Email: dermashiva@rediffmail.com