Quiz

A Patient with Skin Manifestations and Abnormal ECG



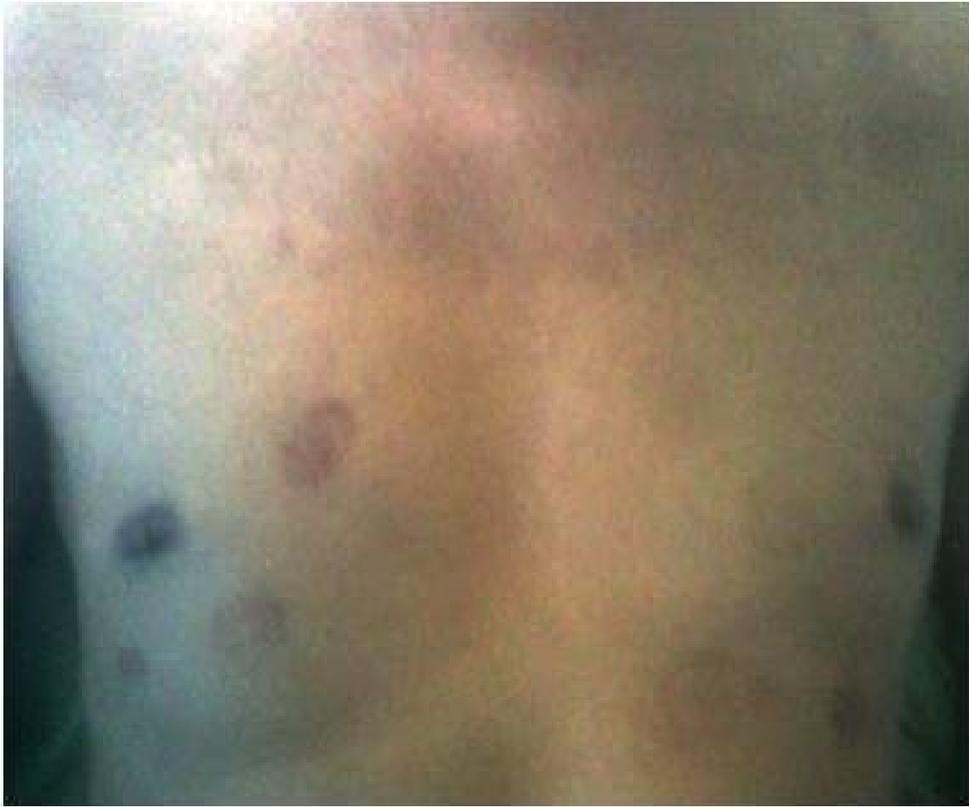

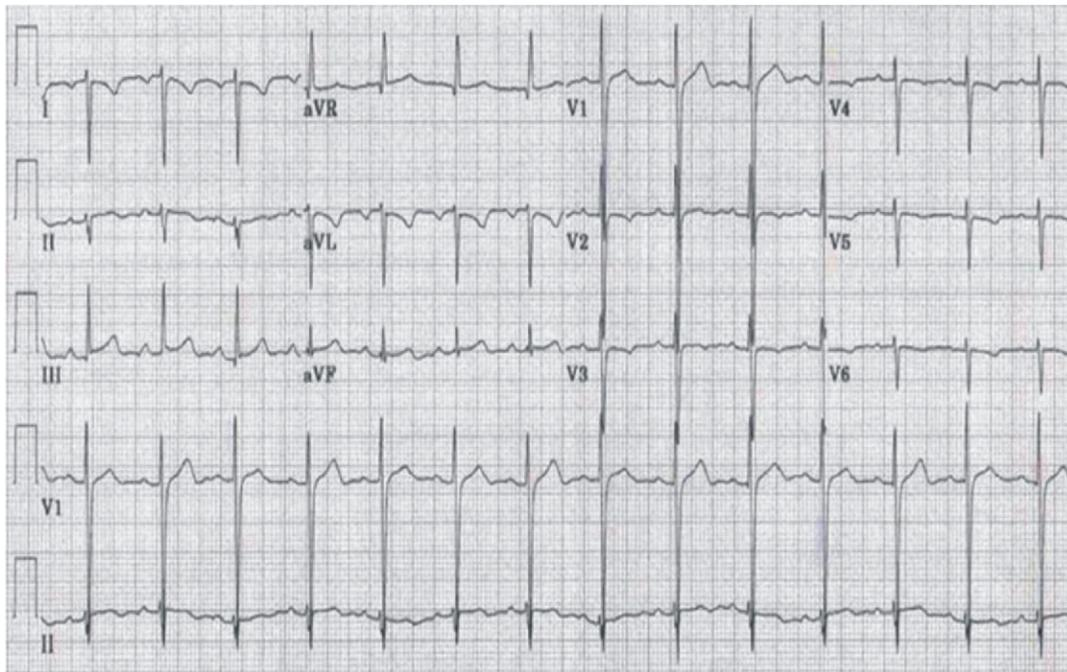

Standard 12 lead ECG of the patient

Corresponding author:

Dr. Venkatesh T K

Department of Medicine,
Sri Devraj Urs Medical College,
Tamaka, Kolar - 563 101.

Answer on page No. 153